Poison Ivy

Candida intertrigo





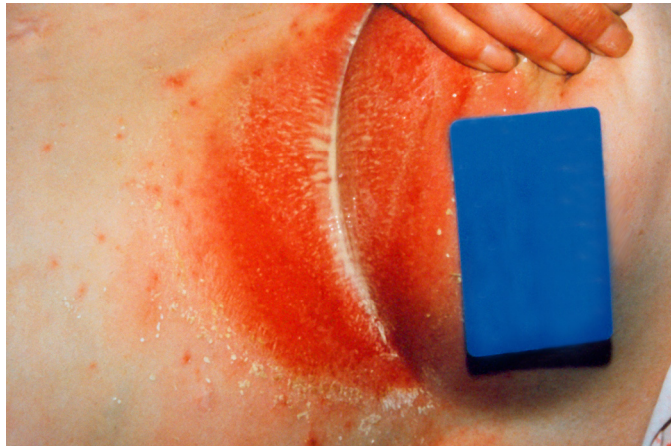

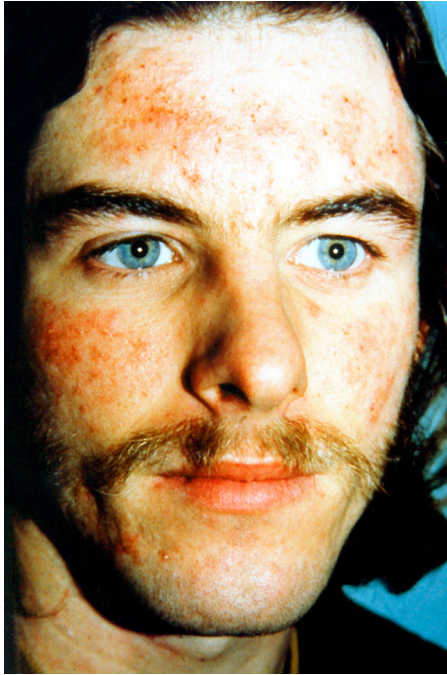

Seborrheic
dermatitis



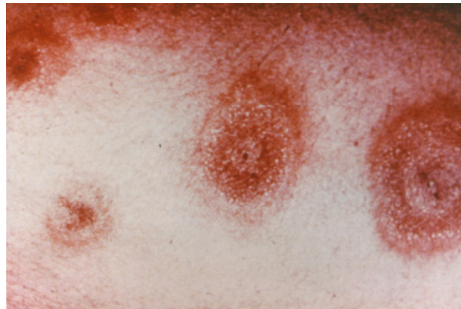

Erythema
multiforme





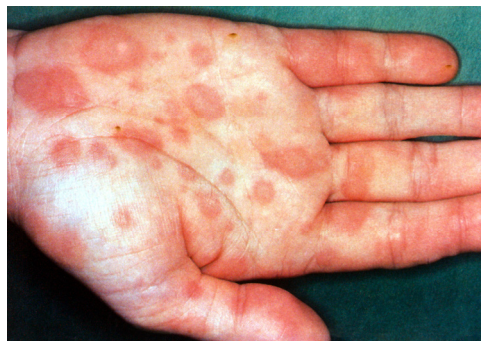

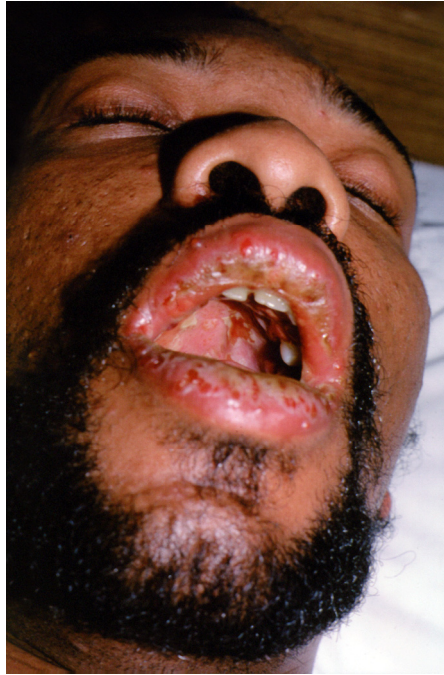

Stevens-
Johnson
syndrome



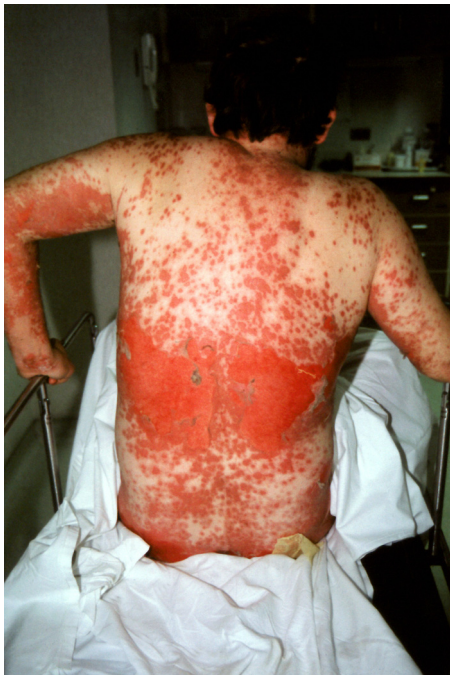

Non-
staphylococcal
induced
Toxic Epidermal
Necrolysis
(TEN)

Bullous impetigo



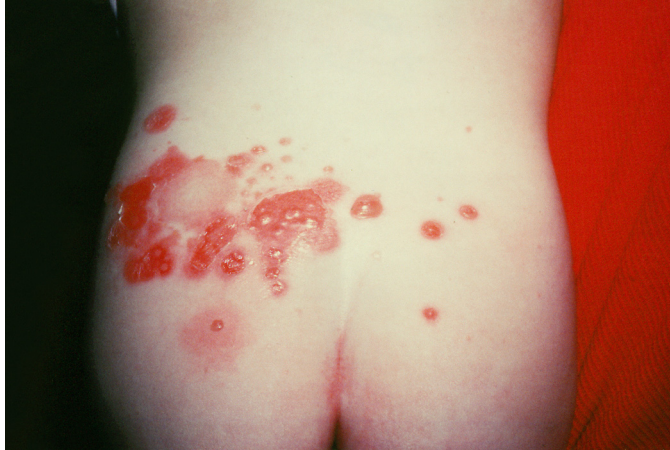

Necrotic ulcer with second degree cellulitis



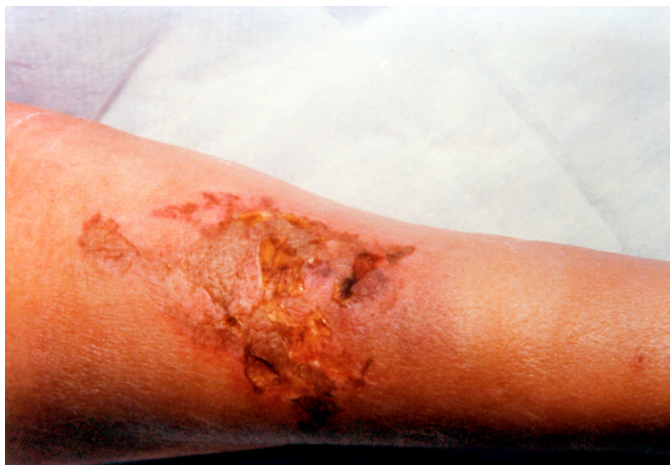

Staphylococcal Scalded Skin Syndrome



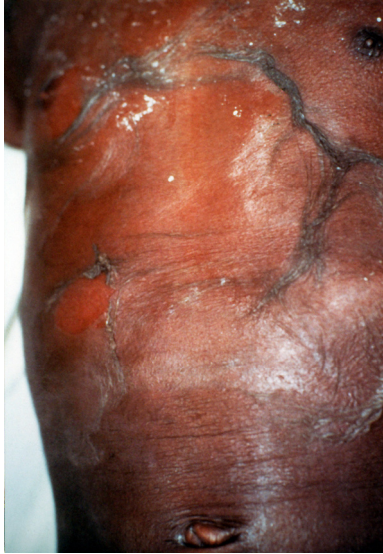

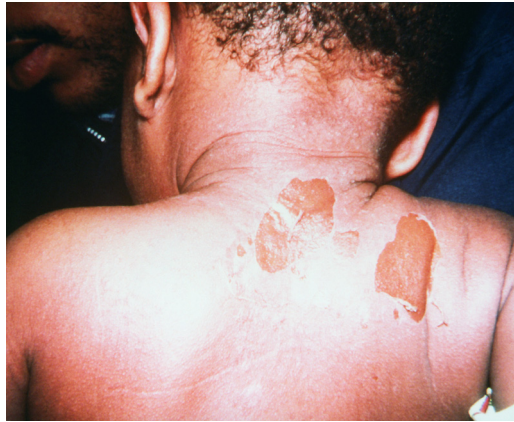

Pemphigus vulgaris (PV)



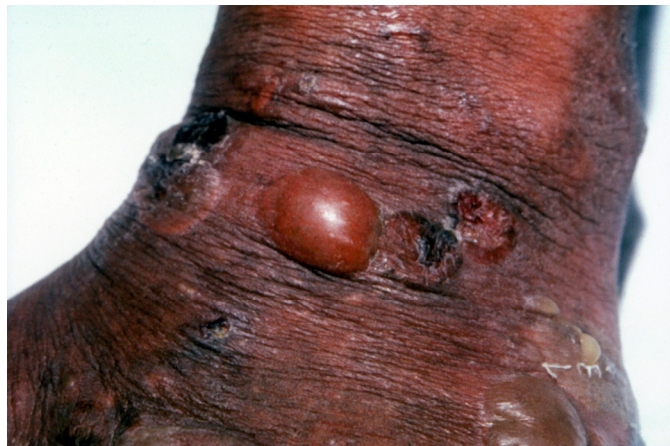

Herpes Simplex Type 1



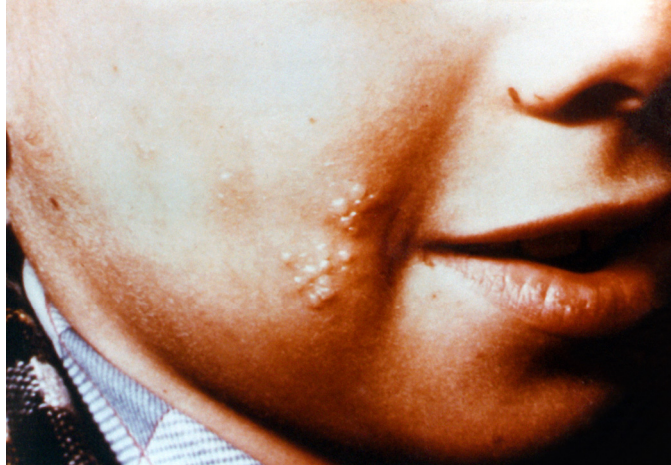

Herpetic whitlow



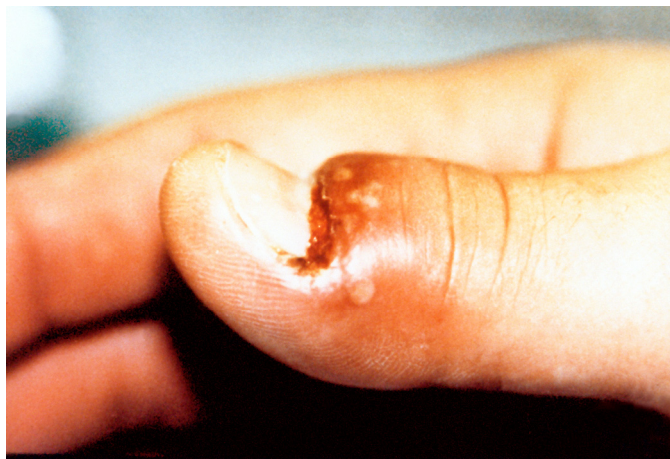

Congenital herpes



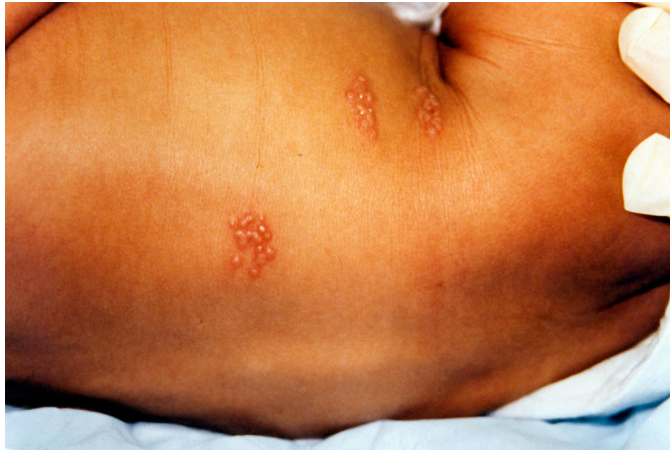

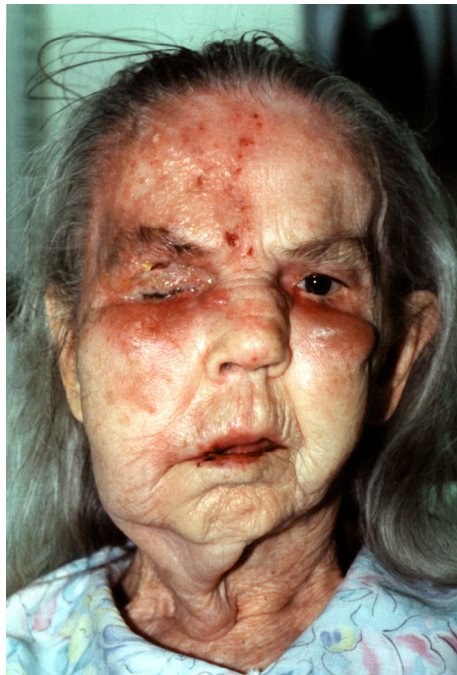

Herpetic infection

Herpes zoster



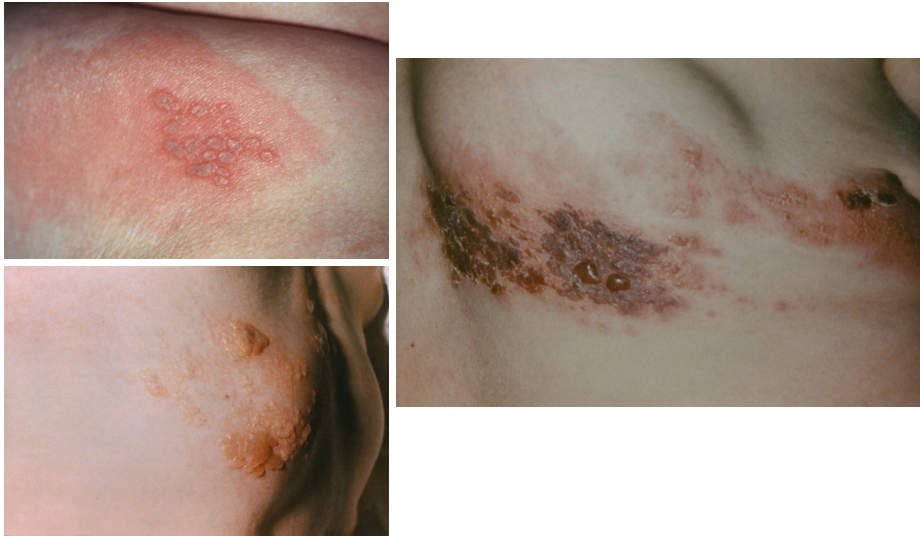

Tinea



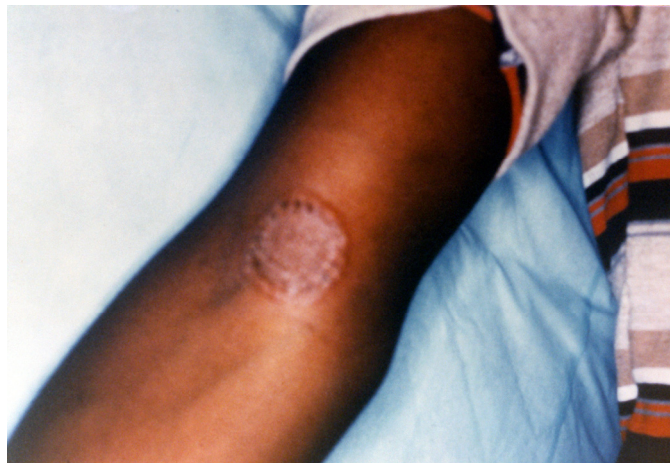

Tinea versicolor



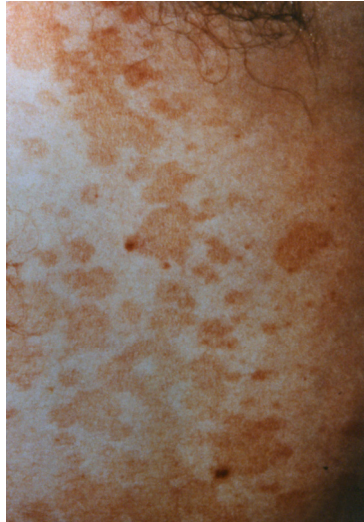

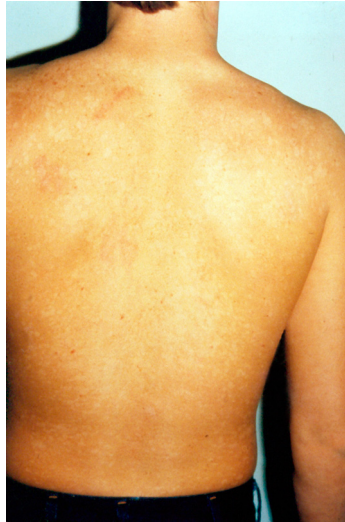

Psoriasis



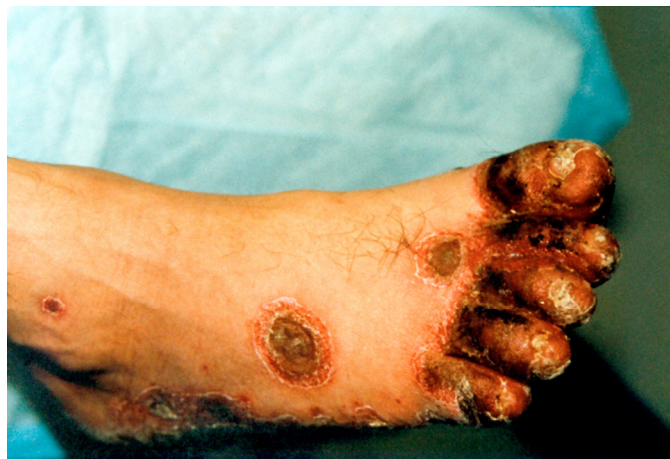

Scabies



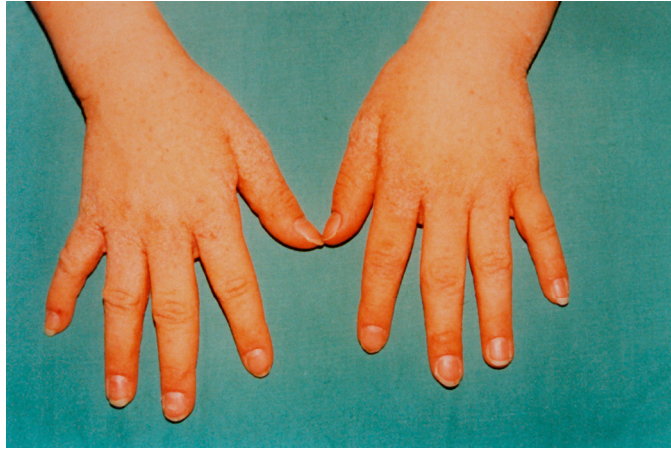

Syphilis



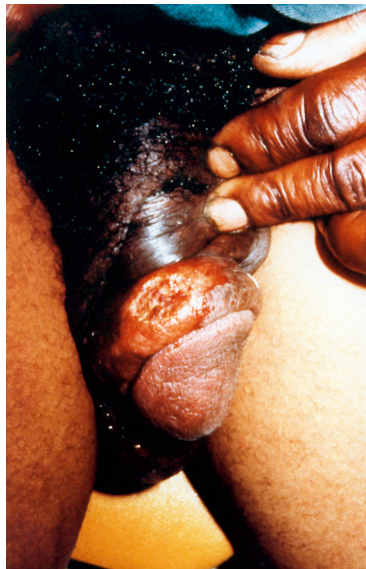

Secondary syphilis

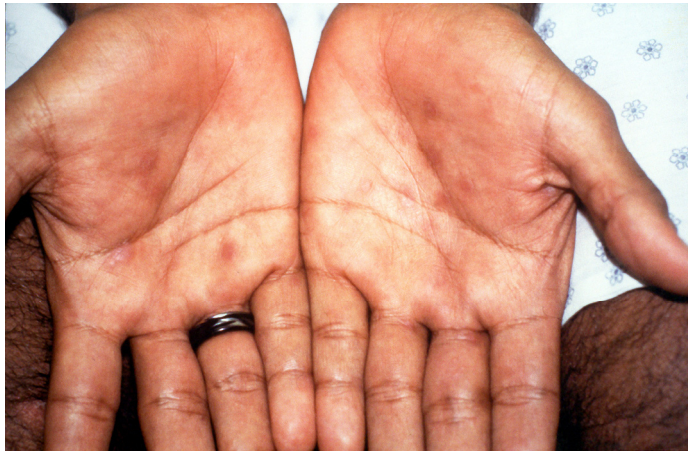

Pityriasis

- With Herald patch



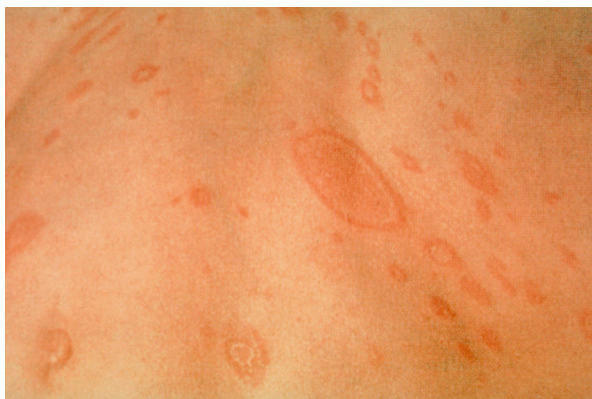

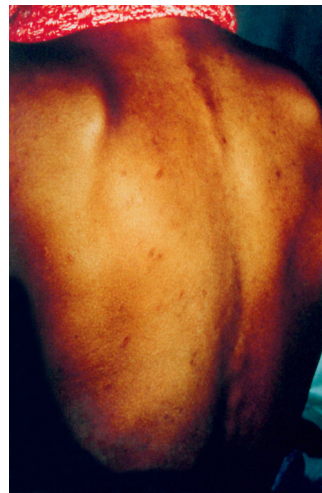

Rubella



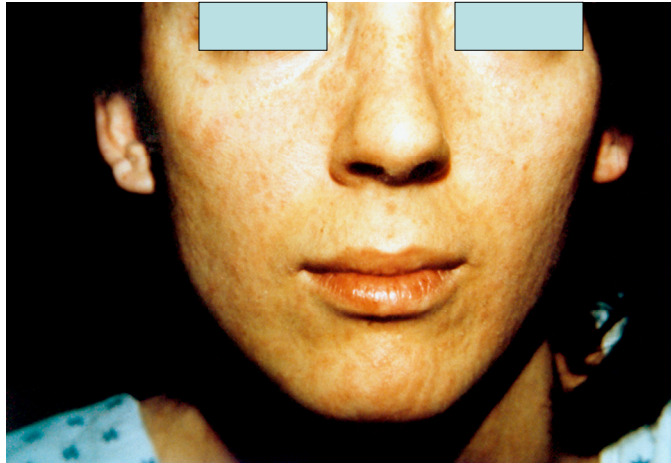

Chickenpox - Varicella



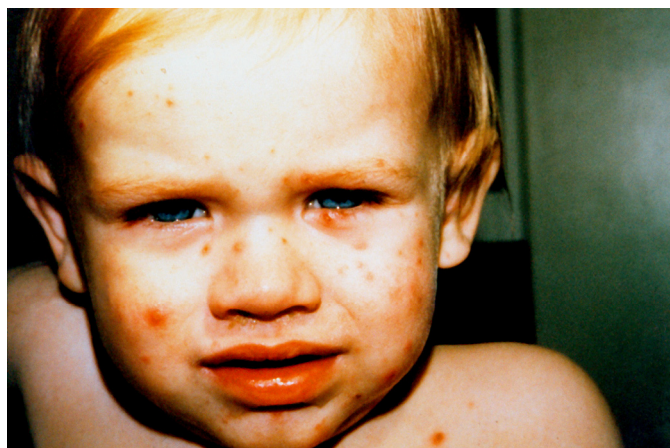

Hand-foot-and-mouth disease



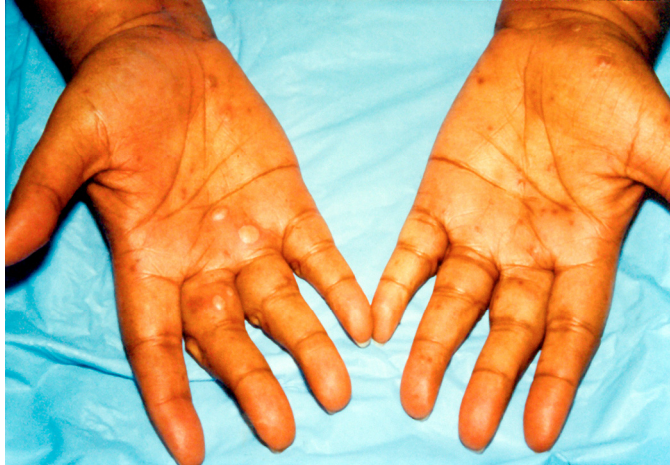

Ecthyma

